

Client: [REDACTED]
 Patient Name: [REDACTED]
 Species: Feline
 Breed:

Gender: Male/Castrated
 Weight: 6.39 kgs
 Age: 4 Years
 Doctor: Navdeep Sandhu, DVM

Animal Emergency Clinic
 12180 Ridgecrest Rd., Ste. 122,
 Victorville, CA 92395
 760-962-1122

Example

Test	Results	Reference Interval	LOW	NORMAL	HIGH
ProCyte Dx (January 6, 2022 8:48 PM)					
RBC	9.23 M/ μ L	6.54 - 12.20			
HCT	40.3 %	30.3 - 52.3			
HGB	12.1 g/dL	9.8 - 16.2			
MCV	43.7 fL	35.9 - 53.1			
MCH	13.1 pg	11.8 - 17.3			
MCHC	30.0 g/dL	28.1 - 35.8			
RDW	25.8 %	15.0 - 27.0			
%RETIC	0.2 %				
RETIC	15.7 K/ μ L	3.0 - 50.0			
RETIC-HGB	12.7 pg	13.2 - 20.8	LOW		
WBC	* 7.68 K/ μ L	2.87 - 17.02			
%NEU	* 59.0 %				
%LYM	* 33.2 %				
%MONO	* 2.9 %				
%EOS	* 3.6 %				
%BASO	* 1.3 %				
NEU	* 4.53 K/ μ L	2.30 - 10.29			
LYM	* 2.55 K/ μ L	0.92 - 6.88			
MONO	* 0.22 K/ μ L	0.05 - 0.67			
EOS	* 0.28 K/ μ L	0.17 - 1.57			
BASO	* 0.10 K/ μ L	0.01 - 0.26			
nRBC	* Suspected				
PLT	265 K/ μ L	151 - 600			
MPV	13.5 fL	11.4 - 21.6			
PCT	0.36 %	0.17 - 0.86			

Smear: +hemoconcentration 40%, RBC morph wnl, WBC est 7K, WBC differential agrees with smear, platelets adequate (w)

* Confirm with dot plot and/or blood film review.

RBC Run



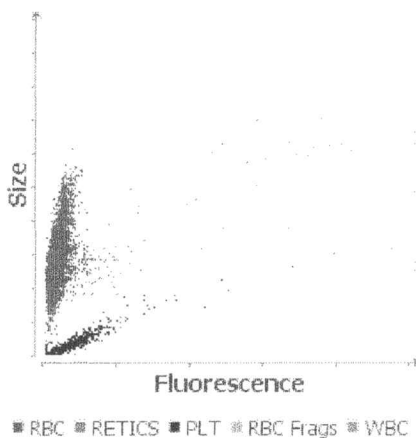

WBC Run

